Tissue and cell reactions to implanted root-end filling materials

Chia-Tze Kao · Chung-Hung Tsai · Tsui-Hsien Huang

Received: 4 September 2004 / Accepted: 24 October 2005 © Springer Science + Business Media, LLC 2006

Abstract The use of root-end filling materials designed to stimulate hard and soft tissue repair in periradicular tissues is highly recommended. The materials should demonstrate good cell and tissue compatibility. The aim of the present study was to compare in vitro biocompatibility and in vivo tissue reaction with calcium hydroxide-based, eugenol-based and mineral trioxide aggregate root-end filling materials. The human osteosarcoma cell line was treated with immersed root end filling materials. The test materials were implanted in rats and the results observed at 6 and 8 weeks. In vitro, the highest survival rate was demonstrated for the mineral trioxide aggregate (p < 0.05). In vivo, a radiopaque ring was evident in the calcium hydroxide implants on the eight-week radiograph. Histopathology revealed eugenol-based material with the inflammatory cells around the implant, with fibrous connective tissue forming around the calcium hydroxide-based analog. The mineral trioxide aggregate appears to be well tolerated by the tissue.

Introduction

The primary objective of root-end surgery is appropriate placement of a seal between the root canal system and the periodontium [1]. An ideal root-end filling material should not only hermetically seal the root-end cavity, but it should

C.-H. Tsai · T.-H. Huang (⊠)

Associate Professor, Institute of Medicine, Institute of Stomatology, Chung Shan Medical University and Department of Dentistry, Chung Shan Medical Hospital e-mail: thh@csmu.edu.tw also be biocompatible, non-toxic, insoluble in tissue fluids, non-resorbable, dimensionally stable, capable of inducing osteogenesis and cementogenesis, easy to prepare and use, sterilizable, radio-opaque, inexpensive, and not susceptible to denaturing in the presence of moisture [1, 2]. A number of research and clinical studies have attempted to identify the ideal root-end filling material [3, 4]. These investigations have focused on preservation of the requisite physical properties and material usage in the surgical site, as well as radiographic assessment of their periadicular tissue response.

Historically, materials that have been advocated for rootend fill include amalgam, a zinc oxide eugenol-based cement (Super-EBA, Bosworth Co., Durham, England), composite resin, glassionomer cement, intermediate restorative materials, mineral trioxide aggregate (MTA, ProRoot, Tlusa Dental, Tulsa, OK, USA) together with many others [5, 6]. As these materials are in direct and prolonged contact with the periodontal tissue, biocompatibility is of primary importance. Previous studies have determined that the root end filling materials are cytotoxic to many cell lines in vitro [7–9]. These materials also inhibit cell growth and the viability of gingival fibroblasts and PDL cells derived from the human periodontium [10]. Biocompatibility studies have shown that MTA is superior to other commonly used root-end filling materials [9, 11, 12].

Outcome varies where root-end filling material is implanted into different animals, as described below. In vivo study of tissue reactions after subcutaneous and intraosseous implantation of MTA and ethoxybenzoic acid cement has shown that these materials are not osteoinductive upon subcutaneous implantation, but rather osteoconductive upon intraosseous implantation. Reactions to intraosseous implants are less intense with both materials in comparison to subcutaneous implantation [13]. Another study of rat connective-

C.-T. Kao

Professor, Institute of Medicine, Institute of Stomatology, Institute of Oral Material Science, Chung Shan Medical University

tissue reaction to implanted MTA has shown a layer of granulation in the dentin wall tubules [14]. Implantation of MTA or Portland cement into adult guinea pigs produced bone healing and was associated with minimal inflammatory response at the implant sites [15]. Further, in vitro biocompatibility study has demonstrated that MTA has a favorable bone reaction when implanted in the tibia and mandible of guinea pigs [16].

The satisfactory experimental results suggest that outcomes should be comparing in vitro and in vivo study. There are no studies that have simultaneously compared biocompatibility of the various root-end filling materials cultured in vitro and implanted in vivo. The aim of the present study was to compare in vitro biocompatibility and in vivo tissue reactions of calcium hydroxide-based, eugenol-based and mineral trioxide aggregate root-end filling materials.

Material and methods

Material preparation

Three kinds of root-end filling materials were compared: calcium hydroxide (Life; Kerr Co. Romulus, MI, USA) and eugenol-based cements (Super EBA; Bosworth Co., Durham, England), and mineral trioxide aggregate (ProRoot; Tulsa Dental, Tulsa, OK, USA). (Table 1) The cylindrical acrylate applicators were 2 mm in diamter and 2 mm in length, and were sterilized before use. The root-end filling materials were mixed and inserted in the applicator hole. After material setting, 30 pieces of the material were sealed in polyethylene tube without adding medium and stored in an incubator at 37°C before the in vivo test. For the in vitro test, three pieces of the set end-filling material were immersed in McCoy's medium for one day and one week. The immersed solutions were then used to detect the cell survival rate.

In vitro testing

Cell suspensions of the human osteogenic sarcoma cell (U₂OS, BCRC no 60187, Food Industry Research and Development Institute, Taiwan) line were seeded into 96-well flatbottomed plates at 5×10^3 cells/well, as determined using a hemocytometer, in complete McCoy's medium (SIGMA; Sigma Chemical Co., St Louis, MO, USA), and incubated in a humidified atmosphere with 5% CO₂ at 37°C for 24 hours. The culture medium was then replaced with 200- μ L aliquots of the test extracts or control media (DMSO 5% prepared as positive control and complete culture medium as negative control), and the cells were then incubated for 24 hours at 37°C in humidified air with 5% CO₂. Test samples were then divided into two groups consisting of cells exposed to the one-day or one-week test extracts. Each well was tested in triplicate.

Table 1 The composition of the root end filling materials	Table 1	The composition of	the root end	filling materials.
---	---------	--------------------	--------------	--------------------

Product		Composition	Reference no.
Super EBA (Bosworth Co., Durham, England)	Powder	Zinc oxide 60% Alumina 34% Natural Resin 6%	0921007
	Liquid	Ortho Ethoxy Benzoic acid 62.5% Eugenol 37.5%	
Life (Kerr Co. Romulus, MI, USA)	Base	Calcium hydroxide 6.01 g Zinc Oxide 1.65 g	2-1032
	Catalyst	Barium Sulphate 4.32 g Polymethylensalicylate Resin 3.98 g Methylsalicyate 1.81 g Barium Sulphate 4.32 g Polymethylensalicylate Resin 3.98 g Methylsalicyate 1.81 g	
MTA (ProRoot, Tlusa Dental, Tulsa, OK, USA)	Powder	Tricalcium silicate, dicalcium silicate, tricalcium aluminate, tetracalcium aluminoferrite, calcium sulfate, bismuth oxide	A040500000100
	Liquid	Distilled water	

After the exposure, cell viability was determined from the ability of the cells to cleave the tetrazolium salt (3-[4,5-dimethylthiazol-2-yl]-2,5-diphenyl tetrazolium bromide; MTT, SIGMA) to a formazan dye. The medium was removed with a sterile pipette, and 200 μ L of phosphatebuffered saline was added to each well, swirled gently for 1 min and then replaced with 100 μ L of complete medium and 10 μ L of a 5-mg/L solution of MTT. The cells were incubated in the MTT/medium solution for 4 hours at 37°C in an atmosphere of 5% CO₂. Then, 100 μ L of a 6.25% solution (vol/vol) of 0.1 mol/L NaOH in DMSO was added to each well, and the plates were incubated overnight to solubilize any formazan crystals that had formed. Plates were shaken for 60 min at room temperature on a plate shaker to achieve uniform color. Optical densities were then measured at 550 nm using a multiwell spectrophotometer. The survival rates are presented as mean \pm standard deviation (%; mean \pm SD). The results were compared using one-way analysis of variance (ANOVA). Differences in treatment means were analyzed using the Student-Newman-Keul test, and considered significant at probabilities of less than 0.05.

Animal implantation test

The experimental protocol was ethically approved by the Animal Care Committee at the Chung Shan Medical University of Taiwan. Forty rats weighing between 150–200 g were quarantined for 2 weeks before commencement of the experimental procedure. Each animal was anesthetized by an intramuscular injection of ketamine and xylazine [17].

Surgery was performed on the leg of each animal, with the site shaved and disinfected with 5% tincture of iodine. Local anesthesia was administered by infiltration with 0.25 mL of 3% lidocaine. After a skin incision in the hip area, the materials were placed inside the muscle proximate to the bone. In the experimental group, each animal received one implant of root-end filler. After secure placement of the implants, the muscle layer and skin were repositioned and sutured with cotton. The control group animals received a water injection to create comparable stress.

Twenty rats were euthanized after 6 weeks using CO₂ overdose, and the remaining 20 animals after 8 weeks. The legs were dissected free and prefixed in 10% formalin. Digitalized X-rays were taken of the implant site of the rat leg. Within an hour, the leg was trimmed back to a final specimen size of approximately 10 mm and fixed in formalin at 4°C for 24 hours. The samples were dehydrated in alcohol, embedded in paraffin and serially sectioned with a microtome set at 5 μ m. Sections were stained with hematoxylin and eosin. Histological slides of the tissue adjacent to the implanted materials were taken through a light microscope.

Results

U₂OS compatibility

The U₂OS cells treated with one-day or one-week immersed root-end filling materials showed the MTA group had the highest survival rate (135.13 \pm 21.68 in one-day group, 106.04 \pm 4.30 in one-week group) (p < 0.05). The survival rates of U₂OS cells treated with one-day or one-week for the calcium hydroxide and eugenol-based materials were not statistically different (p > 0.05; Fig. 1).

X-ray observation

X-ray examination of the implant site revealed that root-end filling materials were properly placed in the tissue. The structure of the root-end filling material was still intact after six weeks of observation (Fig. 2). At eight weeks, the structure of the root-end fillers was still intact, except for the Life material (Fig. 3). A radiopaque ring was visible around the implant for the Life group (Fig. 3d).

Histological observation

Control group

Tissue sections from the rat legs showed muscle layer and some adipose tissue. No inflammatory cells were noted (Fig. 4a).

Calcium hydroxide base-Life

The implant material was surrounded by fibrous tissue with ingrowth of the connective tissue observed at 6 and 8 weeks. No evidence of inflammatory cells, collagen deposition or

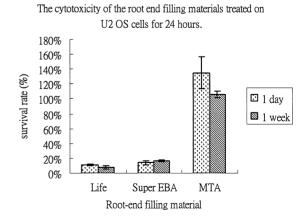

Fig. 1 Survival rates for various immersion-time root-end fillings on U_2OS cells.

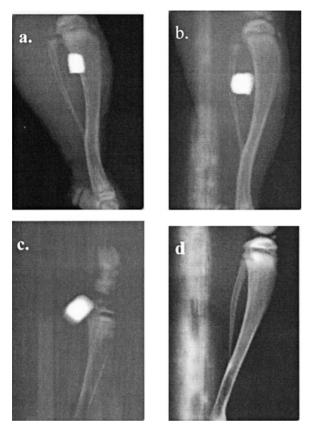

Fig. 2 Radiology examination of root-end filling-material implantation at day 0 for: a) MTA implant; b) Super EBA implant; c) Life implant; d) control group.

mineral deposition was detected in the experiment (Fig. 4b, c and Fig. 5a,b).

Mineral trioxide aggregate base-ProRoot

Muscle structure was evident in the tissue surrounding the root-end filling material by week 6, and a fibrous layer by week 8. There was no evidence of inflammation, collagen deposition or mineral deposition in the experiment (Fig. 4d, e and Fig. 5c,d).

Eugenol-based-super EBA

The muscle structure surrounding the implant consisted of fibrous connective tissue and inflammatory cells at weeks 6 and 8 of observation respectively (Fig. 4f,g and Fig. 5e,f). There was no evidence of mineral deposition.

Discussion

Extracts of root-end filling materials are useful for toxicity screening *in vitro*. This offers the advantages of easy filtration sterilization, and affords examination of the effect of these

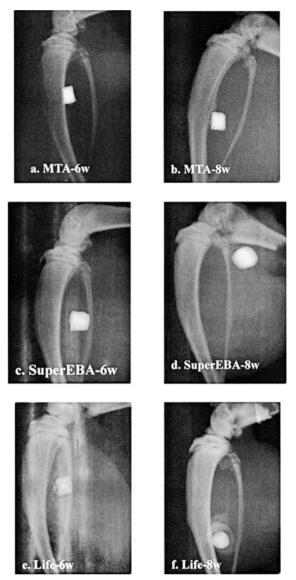

Fig. 3 Radiology examination of root-end implantation for: MTA at weeks 6 (a) and 8 (b), Super EBA at weeks 6 (c) and 8 (d); Life implant at weeks 6 (e) and 8 (f).

materials on cells that are both distant to, and in contact with root end filling material [18]. This *in vitro* extract testing simulates the immediate post-surgical periradicular environment, where toxic elements of the root-end filler may leach into the surrounding fluids in the bony crypt as the filling material is in contact with the osseous tissue. Thus, a human osteogenic sarcoma cell line culture system was employed in our study. These cells closely resemble human osteoblasts in their ability to express high levels of bone markers [19]. The present results show that MTA has the highest biocompatibility in vitro (Fig. 1), confirming the findings of other reports [5, 7, 9, 18]. The low survival rate with calcium hydroxide root-end fillings may be associated with excessive pH of the extracts. Eugenol, which is potentially damaging to cells, is the main component of eugenol-based materials. When

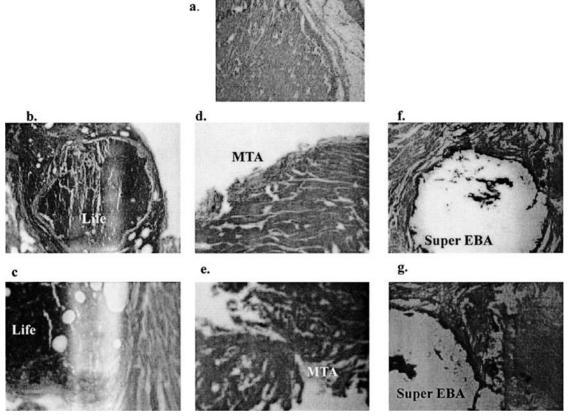

Fig. 4 Histological observation of root-end fillers implanted on the muscle layer of the rat leg (phase contrast microscope, original magnifications $\times 40$ and $\times 100$, hematoxylin and eosin stain): control group

(a), Life implant at weeks 6 at 40 × (b) and 100 × (c), MTA implant at week 6 at 40 × (d) and 100 × (e), Super EBA implant at week 6 at 40 × (f) and 100 × (g).

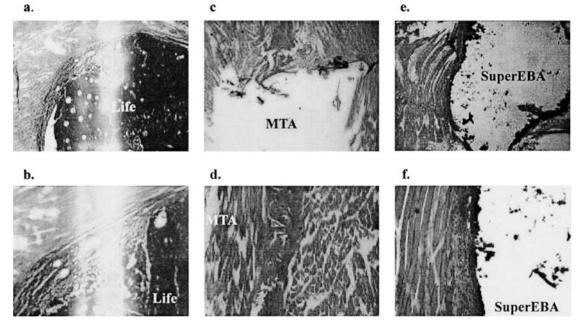

Fig. 5 Histological observation of root-end filling materials implanted on muscle layer of rat leg (phase contrast microscope at $\times 40$ and $\times 100$; hematoxylin and eosin stain): Life implant at weeks 8 at $40 \times (a)$ and

 $100 \times (b)$, MTA implant at week 8 at $40 \times (c)$ and $100 \times (d)$; Super EBA implant at week 8 at $40 \times (e)$ and $100 \times (f)$.

freshly mixed zinc oxide-eugenol cements contact fluid, an immediate and initially high release of eugenol occurs [20]. Eugenol is toxic to Chinese hamster lung fibroblast V79 cells, and can also cause chromosome damage [21]. Thus, when the original extracts of root-end filling materials were added to the cultures, most of the cells did not survive.

In the present investigation, the longest study period was 8 weeks. This may not be sufficient for adequate assessment of long-term response to materials that are intended to be in contact with living tissues in humans for many years, however. Moretton et al. showed that, in terms of life-span, 1 month in rats is equivalent to approximately 30 months in humans [13]. Further, with respect to observed biological response, if material reactions are favorable at 8 weeks, it is unlikely that a subsequent inflammatory reaction will develop barring physiochemical deterioration of the material or its colonization by bacteria, which may form a superficial biofilm with subsequent adverse effects. Thus, time periods of 6 and 8 weeks were used in the present study.

From X-ray observation, only the calcium hydroxidebased implant showed a ring-like radiopaque morphology at 8 weeks relative to the initial radiograph. The rest of the implants showed no change. We suggest that the radiopaque ring probably comes from dissolved implant material. From histopathology observation of the calcium hydroxide implant, there was no evidence of either bone formation or induction. There was ingrowth of connective tissue into the calcium hydroxide implant, however. Dissolution of the periphery of the calcium hydroxide implant may account for the radiopaque ring. The chronic pulp inflammation and complete dentin bridge resulted from calcium hydroxide cement capping on the dog pulp was found [22]. Normally, areas of coagulation necrosis and dystrophic calcification are found in calcium hydroxide implants [23]. The present study demonstrated the existence of a fibrous connective tissuelike structure without necrosis around the calcium hydroxide implant. Although cytotoxicity has been noted for the calcium hydroxide based root-end filling material in vitro, it does not appear to produce any tissue necrosis in present findings.

From in vitro study, the highest survival rate was demonstrated for MTA in Fig. 1, indicating its biocompatibility. In vivo, MTA-toxicity study over 7, 15, 30, 60 and 90 days showed moderate inflammatory response developed in subcutaneous connective tissues in rats at 7 days [24]. Inflammation had reduced by day 60 and, by day 90, the implant material was surrounded by an increasingly thick fibrous connective tissue [24]. The present study showed that fibrous tissue surrounding the MTA muscle implant at weeks 6 and 8. No inflammatory cells were found. The fibrous connective tissue appears to indicate that the material was well tolerated by the tissue. In the present study, there were different outcomes with respect to tissue as comparing the calcium hydroxide-based and MTA implant sites. It has been demonstrated that MTA causes hard-tissue deposition in rat subcutaneous connective tissue [14]. However, this was not replicated in the present study.

The zinc oxide eugenol cements have been recommended for root-end fillings by clinicians for many decades [25-27]. The eugenol based cement was promoted as root end fillings [27]. A significantly higher success rate has been demonstrated for root-end fillings using two versions of zinc oxide eugenol (IRM, super EBA) in comparison to amalgam [28]. Pitt Ford et al. have shown that tissue response to eugenolbased cement involves toleration rather than bioacceptability [28]. The results of our in vitro study showed low survival rate for Super EBA. Implant assay revealed that inflammatory cells surrounded the material at weeks 6 and 8. The structure of the tissue change is dystrophic. A frequent finding on histological examination is the presence of giant cells on the surface of the root-end filling material [29, 30]. The cause of this inflammatory reaction may be either the predominantly moderate inflammatory response initially observed with subcutaneous implantation of Super EBA, which is probably attributed to ortho-ethoxybenzoic acid [31] or eugenol irritation [32]. Thus, it is concluded that based on the in vitro and in vivo results of the present study, that Super EBA is not biocompatible.

Conclusion

This study demonstrates that in vivo tissue reaction and in vitro cell reaction results can differ. High survival rates were demonstrated from in vitro testing of cultured cells exposed to MTA root-end fillings. In vitro testing of the calcium hydroxide-based root-end materials indicates good biocompatibility. By contrast, good cell or tissue reactions were not demonstrated for the eugenol-based root-end filling materials in the present study.

Acknowledgements The authors acknowledge the grants from National Science Center of Taiwan (NSC-93-2314-B-040-018) for supporting this project

References

- B.G. CARR. Surgical endodontics. IN: Pathways of the pulp, 6th ed. St. Louis: Mosby, (1994) 531.
- 2. M. TORABINEJAD, T. F. WATSON and T. R. PITT FORD, *J Endodon*. **19** (1993) 591.
- 3. J. OYNICK and T. OYNICK, J Endodon 4 (1978) 203.
- 4. J. L. CUTMANN, Anesth Pain Cont Dent 2 (1993) 223.
- 5. J. AQRABAWI, Br Dent J 188 (2000) 266.

- 6. M. TORABINEJAD, C. U. HONG, F. McDONALD, T.R. PITT FORD, *J Endodon* **21** (1995) 349.
- 7. M, PELTOLA, T. SALO and K. OIKARINE, Endod Dent Traumat 18 (1992) 120.
- 8. G. R. BRUCE, N. J. McDONALD and R. J. SUDISKIS, *J Endodon* **19** (1993) 288.
- 9. M. TORABINEJAD, C. U. HONG, T. R. PITT FORD and J. D.KETERING, *J Endodon* **21** (1995) 482.
- M. MAKKAWY HANY-ANWAR, S. KOKA, M. T. LAVIN and N. O. EWELDSEN, J Edodon 24 (1998) 477.
- 11. E. J. FISHER, D. E. ARENS and C. H. MILLER, *JEndodon* 24 (1998) 176.
- M. TORABINEJAD, R. K. HIGA, D.J. MCKENDRY and T. R. PITT FORD, *J Endodon* 20 (1994) 159.
- T. R. MORETTON, C. E. BROWN, J. J. LEGAN and A. H. KAFRAWY, *J Biomed Mater Res* 52 (2000) 528.
- 14. R. HOLLAND, V. SOUZA, M. J. NERY, I. M. FARACO JOUNIOR, P. F. E. BERNABE, J. A. OTOBONI FILHO and J. DEZAN, *Braz Dent J* 13 (2002) 23.
- J. SAIDON, H. J. ZHU, K. SAFAVI and L. S. W. SPANGBERG, Oral Surg Oral Med Oral Pathol Oral Radiol Ended 95 (2003) 283.
- M. TORABINEJAD, T. R. PITT FORD, H. R. ABEDI, S. P. KARIYAWASAM and H. M. TANG, *J Endodon* 24 (1998) 468.

- 17. J. SAIDON, J. HE, Q. ZHU, J. SAFAVI and L. S. W. SPANGBERG, Oral Surg Oral Med Oral Pathol Oral Radiol Endod 95 (2003) 483.
- K. KEISER, C. C. JOHNSON and D. A. TIPTON, *J En*dodon 26 (2000) 288.
- T. MIYAHARA, H. KOMIYAMA and A. MIYANISHI, Calcif Tissue Int 54 (1994) 165.
- 20. W. R. HUME, J Am Dent Assoc 113 (1986) 789.
- 21. M.Y. CHOU, Chin Dent J 6 (1987) 182.
- 22. I. M. FARACO Jr and R. HOLLAND, *Dent Traumatol* 17 (2001) 163.
- 23. D. F. MITCHELL, J Am Dent Assoc 59 (1959) 954.
- 24. M. YALTIRIK, H. OZBAS, B. BILGIC and H. ISSEVER, *J Endodon* **30** (2004) 95.
- 25. G. F. GARCIA, Revista Odontologyica 2 (1937) 145.
- 26. E. NICOLLS, British Dental J (1965) 59.
- 27. S. O. DORN and A. H. GARTNER, J Endodon. 16 (1990) 391.
- 28. T. R. PITT FORD, J. O. ANDREASEN, S. O. DORN and S. P. KARIYAWASAM, J Endodon 20 (1994) 381.
- 29. T. R. PITT FORD, J. O. ANDREASEN, S. O. DORN and S. P. KARIYAWASAM, *Inter Endod J* 28 (1995a) 273.
- 30. T. R. PITT FORD, J. O. ANDREASON, S. O. DORN and S. P. KARIYAWASAM, J Endodon 21 (1995) 13.
- 31. R. N. BROWN, Boca Raton: CRC press, (1985) 85.
- 32. D. WELKER and G. NEUPERT, *Dtsch Zahnarztl Z* **30** (1975) 522.